



11 8 11

# Collapsed Bite :

- Overly worn front teeth.
- Bite treatment followed by anterior rehabilitation.



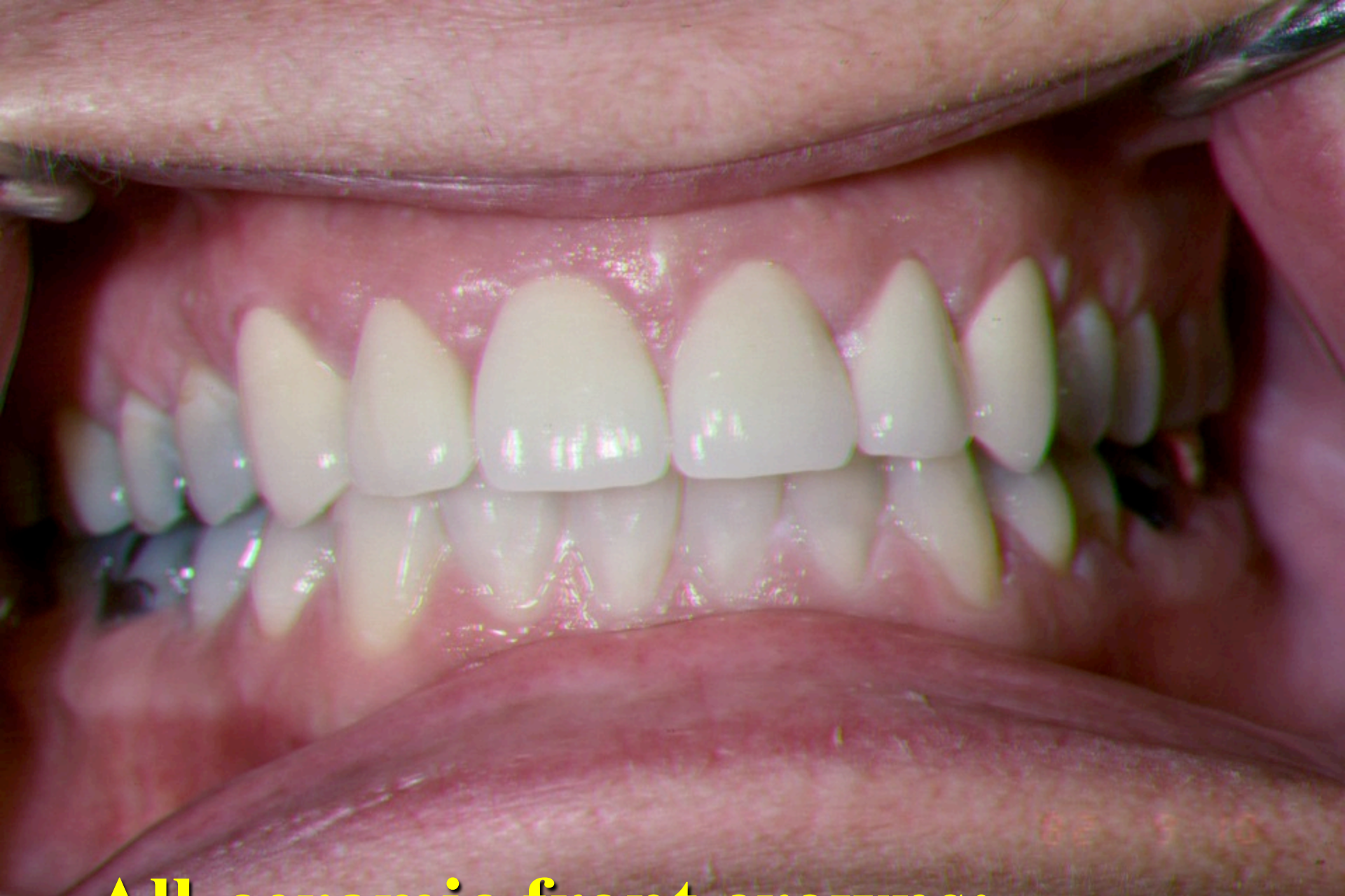

**All-ceramic front crowns:**